

See discussions, stats, and author profiles for this publication at: <https://www.researchgate.net/publication/233932041>

Ultrasonography of superficial lymph nodes: Benign vs. malignant

Article in *Medical Ultrasonography* · December 2012

Source: PubMed

CITATIONS

116

READS

134,302

5 authors, including:



Sorin M Duda

Iuliu Hațieganu University of Medicine and Pharmacy

136 PUBLICATIONS 1,561 CITATIONS

[SEE PROFILE](#)



Manuela Lenghel

Iuliu Hațieganu University of Medicine and Pharmacy

50 PUBLICATIONS 724 CITATIONS

[SEE PROFILE](#)



Carolina Botar Jid

Iuliu Hațieganu University of Medicine and Pharmacy

59 PUBLICATIONS 1,027 CITATIONS

[SEE PROFILE](#)



Dan Vasilescu

Iuliu Hațieganu University of Medicine and Pharmacy

28 PUBLICATIONS 494 CITATIONS

[SEE PROFILE](#)

Ultrasonography of superficial lymph nodes: benign vs. malignant

Sorin M. Dudea, Manuela Lenghel, Carolina Botar-Jid, Dan Vasilescu, Magdalena Duma

Radiology Department, "Iuliu Hațieganu" University of Medicine and Pharmacy, Cluj-Napoca, Romania

Abstract

The aim of the paper is to review and illustrate the current status of the knowledge on the applications of ultrasonography in superficial lymph node disease diagnosis. The grey-scale and Doppler ultrasonographic signs pointing to benignity or malignancy are presented, illustrated and their diagnostic usefulness is discussed. Peculiar types of lymphadenopathy such as inflammatory, tuberculous, lymphoma and metastasis of different origins are also discussed. The paper briefly reviews the nodal applications of some recent technical developments such as contrast and sonoelastography.

Keywords: ultrasonography, lymph node, metastasis, Doppler.

Accurate staging is of paramount importance for the workup and prognosis of tumors that may produce superficial lymph node metastasis. In this respect, it has been shown that unilateral nodal metastasis in patients with head and neck malignancies lowers the five years survival rate by 50% and that bilateral malignant nodes will further reduce the survival rate to 25% [1].

Palpation, as a diagnostic means, is unreliable. Small metastatic nodes or even moderate size nodes in thick neck patients may be missed while large inflammatory or specific nodes may be mislabeled. The sensitivity of palpation in detecting superficial nodal metastasis from melanoma was only 41.5% [2].

For more than two decades, ultrasonography (US) has been used as a highly accurate and cost effective diagnos-

tic tool for superficial lymph node assessment. Reports as early as the mid eighties showed the diagnostic potential of US [3]. By the turn of the millennium, the role of US in lymph node staging appeared to be settled [4,5]. In spite of the tremendous progress in image resolution induced by high frequencies and signal processing, in spite of the advent of color and power Doppler and, more recently, elastography and contrast enhancement, some controversies still persist. They are due to the fact that, at times, the "golden standard" is not so golden. Fine needle aspiration biopsy (FNAB) with cytology assessment of the specimen may produce equivocal reports, not contributive to the treatment, in as many as 20% of the patients [6]. Sohn et al [7] reported the presence of thyroid cancer metastasis in one third of the cases of lymph nodes with suspicious ultrasound features having a FNAB report negative for malignancy.

Furthermore, the pool of knowledge gathered in the last decade changed the way some classic ultrasonographic signs are interpreted and valued. Quite often, "classic" signs of benignity or malignancy are misleading.

The aim of the paper is to review and illustrate the current status of the knowledge on the applications of ultrasonography in superficial lymph node disease diagnosis.

Received 15.10.2012 Accepted 25.10.2012

Med Ultrason

2012, Vol. 14, No 4, 294-306

Corresponding author: Sorin M. Dudea

Radiology Department

Emergency Clinical University Hospital

"Iuliu Hațieganu" University of Medicine

and Pharmacy, Cluj-Napoca

1-3 Clinicilor str, 400006

Cluj-Napoca, Romania

E-mail: dudea@clicknet.ro

Technical considerations

Linear array, high frequency transducers should be used for the assessment of superficial lymph nodes. Small footprint, large bandwidth transducers with central frequency above 10 MHz are ideal. In these circumstances, standoff pads are not necessary. The highest available Doppler frequency should be used, with low wall filter

settings and color gain adjusted immediately below the level of nonvascular flickering within tissues.

Diagnostic criteria

Normal superficial lymph nodes are not palpable and, quite often, they are not seen with US. Inflammatory or “reactive” nodes may become apparent on US, still being

Table I. Classic US criteria used in differentiating benign vs. malignant lymph nodes.

Criterion	Benign	Malignant
B scan criteria		
Size	small	large
shape	oval	rounded
hilum	present	absent
echogenicity	moderate or low	marked hypoechoic
margins	sharp	irregular, blurred, angular, invasive
Structural changes	absent	present
– focal cortical nodules		
– intranodal necrosis		
– reticulation		
– calcification		
– matting		
Soft tissue edema	may be present	absent
Doppler criteria		
Flow	absent	present
Vessel location	central	peripheral
Vascular pedicles	single	multiple
Vascular pattern	regular	chaotic
Impedance values	low	high

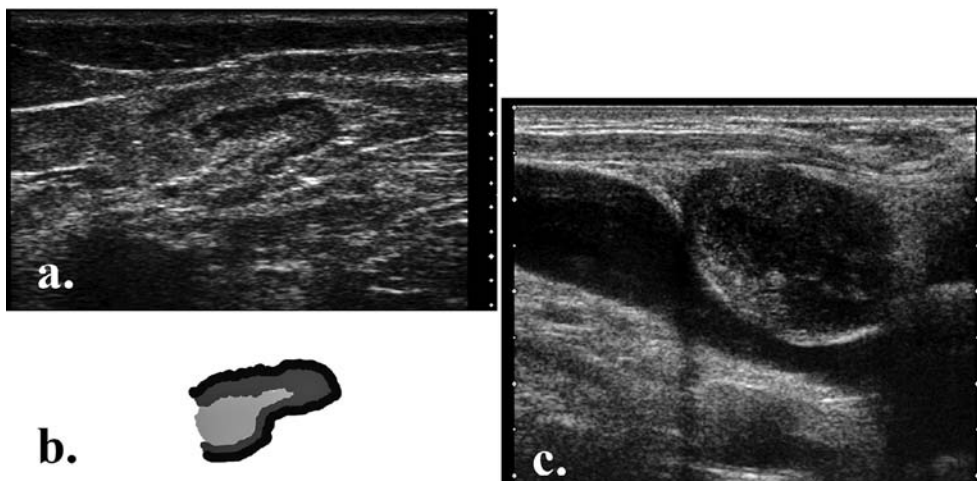

Fig 1. Typical US appearance of lymph nodes: typical reactive node image (a) and schematic drawing (b): the node is elongated, oval, with hypoechoic cortex peripherally (black), paracortex underneath it (dark grey) and echogenic hilum comprising the medulla in the center (light grey); c) typical malignant node: rounded, hypoechoic and inhomogeneous, with no visible hilum and indenting the neighboring jugular vein.

impalpable. Palpable and visible nodes may be benign or malignant.

The US diagnostic criteria used to separate benign from malignant lymph nodes are: size, shape, presence or absence of the hilum, echogenicity, margins, structural changes such as focal cortical nodules, intranodal necrosis, reticulation, calcification, matting and soft tissue edema. Doppler criteria include presence of flow, central or peripheral distribution, number of vascular pedicles, vascular pattern, and impedance values (RI, PI). The classic signs used to differentiate between benign and malignant are summarized in table I and illustrated in figure 1.

Although they apply to all superficial lymph nodes, these criteria were developed mainly by studying the nodes of the neck [1,6,8-14]. In order to appreciate their value, a critical appraisal of these criteria is mandatory.

B scan criteria

Size

The axial, or transverse, diameter of the node was used as a diagnostic criterion. Nodes with diameters less than the cutoff point were considered benign. In the neck, different cutoff points were proposed, according to the anatomic level, as summarized in table II.

Obviously, size alone cannot be relevant, as metastatic nodes may be small and acute inflammatory or specific

nodes, quite large. It has been shown that the size of the lymph nodes is not an accurate predictor of metastasis, at least in the N0 neck [14]. The smaller the size, the greater is the sensitivity but the worse the specificity and vice-versa (fig 2).

Size was demonstrated to be of value in the follow-up of lymph nodes. The increase in lymph node size on consecutive examinations performed in patients with known carcinoma is highly suspicious for metastatic nodal involvement. In proven metastatic nodes, size reduction on serial examinations is a useful indicator for monitoring patient's response to treatment [1].

The use of combined criteria of Doppler US and nodal short-axis diameter may facilitate earlier detection of metastatic nodes than does the use of the single criterion of size. They may also increase the ability to predict benign, reactive nodes in cases with equivocal appearance [15].

In a study conducted by Kim HC and coworkers, 3 D ultrasonography was used to measure the volume of cervical lymph nodes, and a cut off volume of 0.7 cm was found to have 80% sensitivity and 90% specificity for differentiating metastatic from reactive lymphadenopathy [16].

Shape

Benign nodes are oval or elongated while malignant nodes are often described as rounded (see figure 1). The

Table II. Cutoff level of axial nodal diameter in the neck, for the diagnosis of malignancy and the respective diagnostic relevance.

Author	Level	Cutoff (mm)	Diagnostic value (%)	Notes
Van den Brekel et al 1998 [14]	1	5	SE=77 SP=72	
	1	10-11		High SP for malignancy
	2	8	SE=81 SP=80	
	2	7		More useful when clinical findings are negative
	3-6	6	SE=76 SP=89	
	2	7		Final suggested cutoff values
Yonetsu et al 2001 [15]	1,3-6	6		
	1	8-9	SE>85 SP>90	
	2	9		
	3-4	7		
	1	6	SE=89 SP= 94	When combining size & Doppler criteria
Ahuja et al 2005 [8]	2	7		
	3-4	5		
	1, 2	9		
	3-6	8		

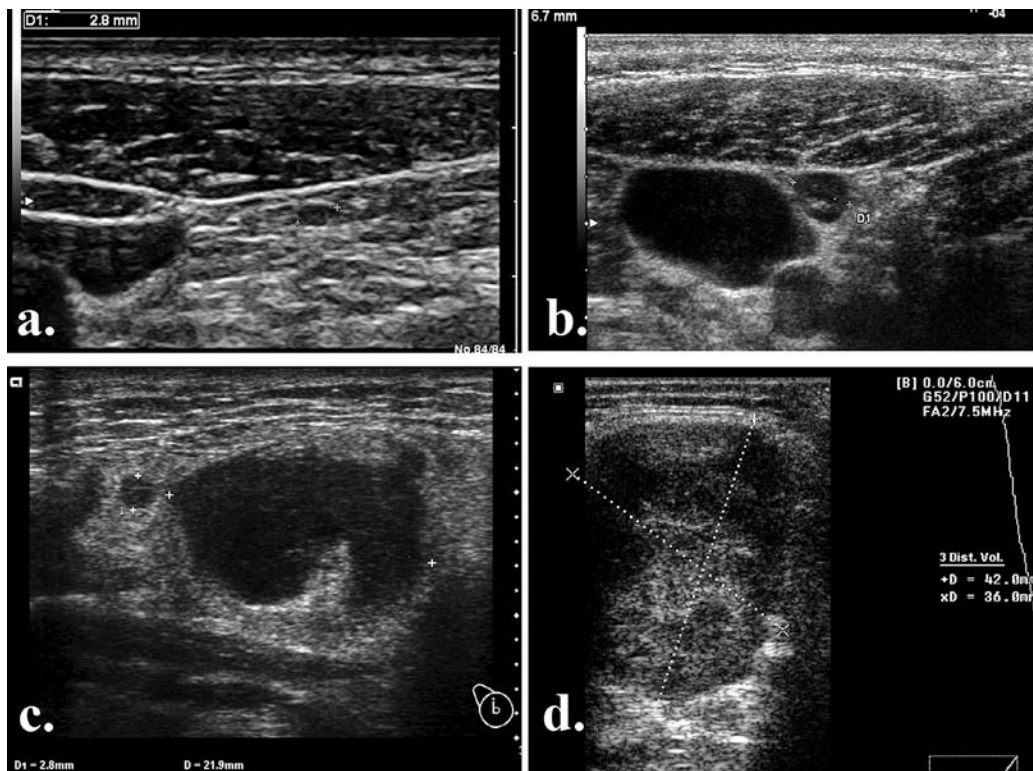

Fig 2. Irrelevance of lymph node size: a) small (2,8mm) benign node; b) small (6,8 mm) malignant node; c) large (22mm) inflammatory submandibular node; d) large (42 mm) lymphoma node.

ratio between the longitudinal axis (L) of the node and the nodal transverse or short axis (S), also termed as axial diameter, is used to define the nodal shape. The long axis of an oval benign node will be at least two times greater than the axial diameter, situation that may be described as $L/S > 2$ or $S/L < 0.5$ [6,8]. In malignant, rounded nodules, the value of L/S is less than 2 or even < 1.5 or $S/L > 0.5$ [1,7,8] (fig 3). In another study, the values of sensitivity and specificity for the diagnosis of nodal metastasis, based on the cutoff transverse to longitudinal ratio above 0.65 were 66% and 92%, respectively [14].

Shape may also be misleading as normal or reactive parotid and submandibular nodes are usually rounded, exhibiting S/L ration grater than 0.5 [1,8] (fig 4) . Not only metastatic but also lymphomatous nodes are rounded. Furthermore, nodes in nonmalignant conditions such as tuberculosis, Kimura or Rosai –Dorfman disease are also described as being rounded [8].

Hilum

Normal and reactive nodes present a central echogenic hilum that interrupts the continuity of the cortical and is continued with the perinodal fat tissue. This appearance is due to the abutment of multiple medullar sinuses acting as interfaces [1,8,11]. It has been shown that about

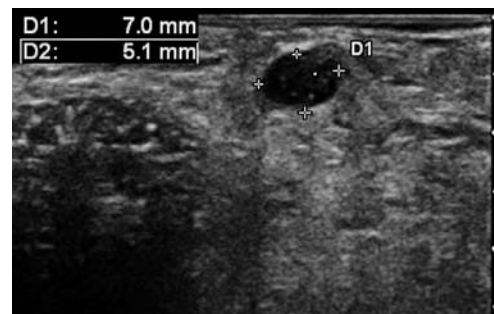

Fig 3. Small, “wider – than – tall” malignant node with $S/L = 1,37$.

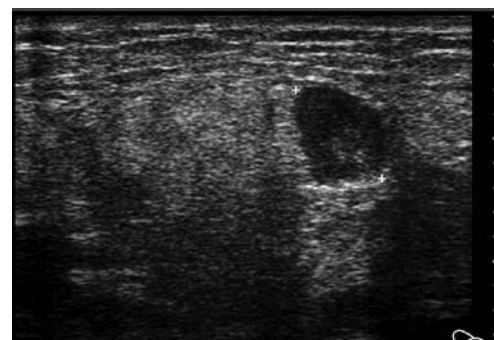

Fig 4. Rounded inflammatory submandibular node.

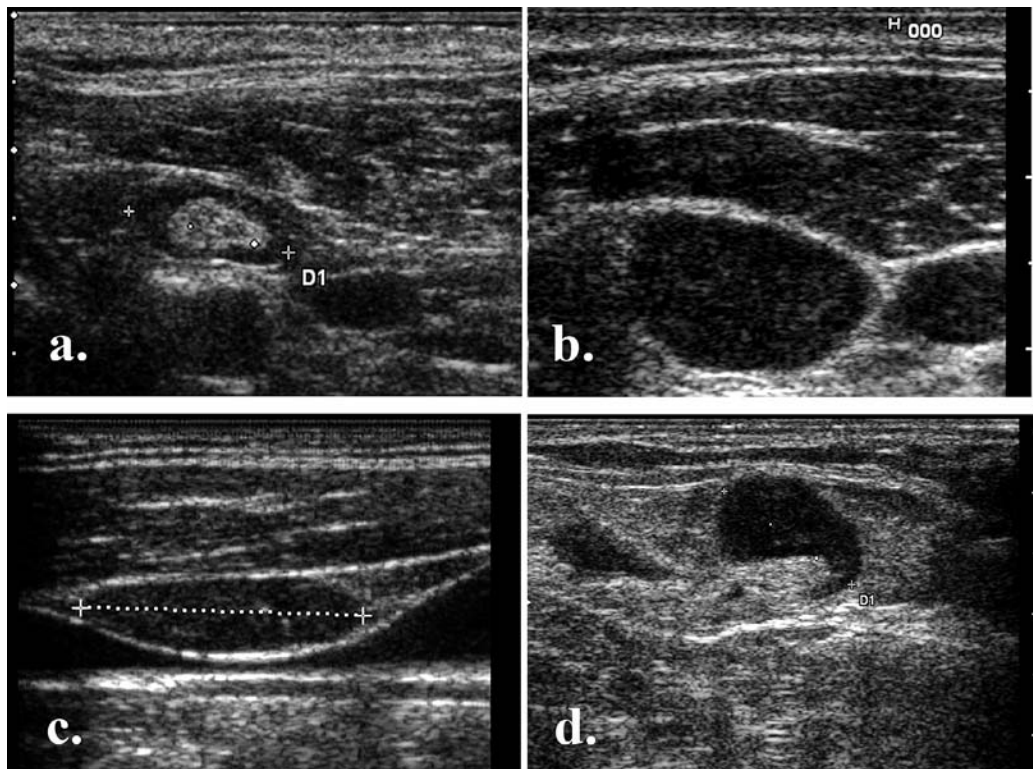

Fig 5. Nodal echogenic hilum: a) benign node with echogenic central hilum; b) malignant node with absent hilum; c) benign node displaying no hilum; d) malignant node with visible hilum.

90% of benign cervical nodes with a diameter above 5mm display an echogenic hilum [1] (fig 5a).

Malignant nodes are, traditionally, described as having no visible hilum [1,8,11,17]. The absence of an echogenic hilum due to replacement or effacement is considered to represent diagnostic criteria of abnormality and is significantly greater in malignancies than in benign lesions [18,19]. In a study, absent hilum was found in 83% of metastatic nodes while only 26% of tubercular and 28% of lymphomatous nodes had absent hilum [6] (fig 5b).

However, even from these results it is obvious that benign nodes may also have no visible hilum while some malignant nodes may still exhibit hilar echogenicity (fig 5c,d). It was shown that loss of fatty hilum is not a definite criterion for differentiation between malignant and benign lymph nodes [7]. Absence of hilum was found in as many as 9% of reactive lymph nodes [6].

The association of round shape and absent echogenic hilum, termed as a stringent criteria for malignancy, had high specificity but questionable sensitivity [2].

Echogenicity

Both reactive and malignant lymph nodes are hypoechoic compared to neighboring strap muscles. Lympho-

matous, tuberculous and lymphadenitis nodes are also hypoechoic; therefore hypoechogenicity is not a useful diagnostic sign [1,8]. On contrary, focal or diffuse hyperechogenic nodes (with higher echogenicity than the surrounding muscles), are encountered in papillary or medullary thyroid cancer metastasis, due to intranodal thyroglobulin deposits [1,7,8]. In our experience, metastasis from squamous cell carcinomas display, quite often, echogenicity comparable to or higher than that of neck muscles, as well (fig 6).

Margins

Benign nodules are characterized by sharp margins. Irregular margins were found in only 7% of reactive lymph nodes [6]. However, malignant nodules often exhibit sharp margins as well. In these cases, tumor infiltration leads to high impedance mismatch [1] (fig 7a).

Blurred margins may be observed in acute inflammatory nodes. In melanoma patients, irregular or angular nodal margins represent a criterion of suspicion for metastasis [2]. In malignancy, irregular and blurred margins usually indicate, just as does frank invasive contour, extracapsular and extranodal spread and bear a severe prognosis [1,8] (fig 7b).

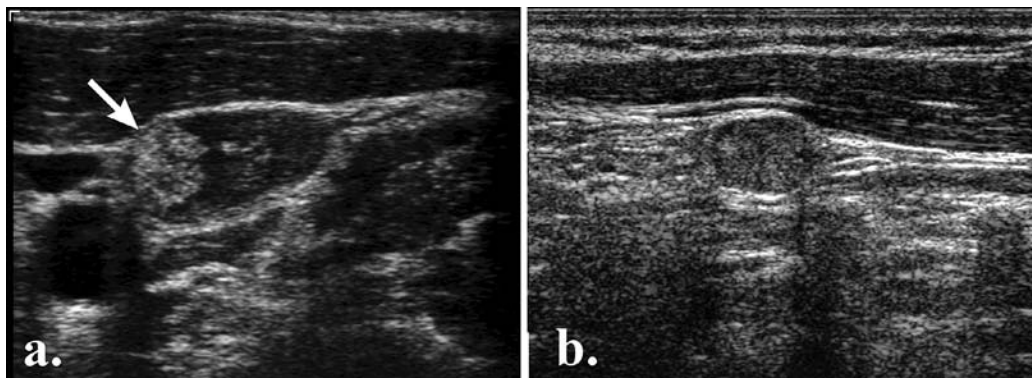

Fig 6. Echogenic metastatic nodes: a) heavy echogenic deposits (arrow) in papillary thyroid cancer nodal metastasis; b) relative echogenic metastatic node from a squamous carcinoma of the nasopharynx.

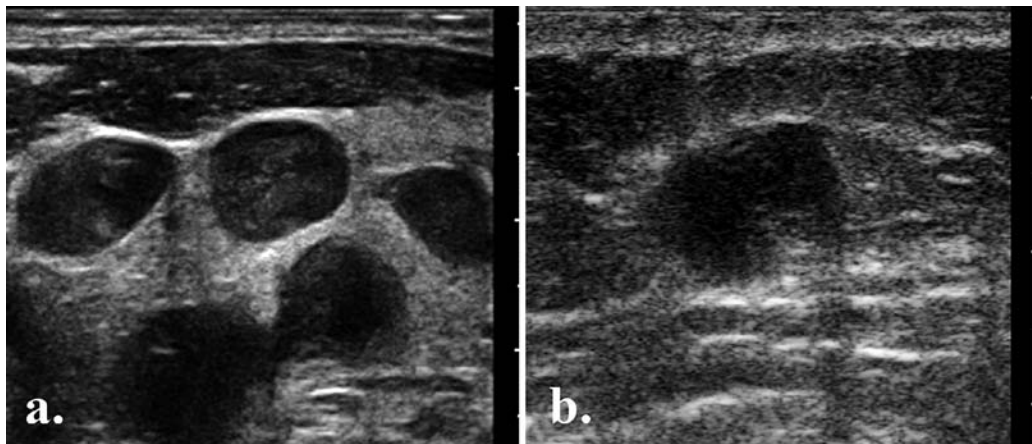

Fig 7. Margins of malignant nodes : a) sharp margins; b) blurred, invasive margins.

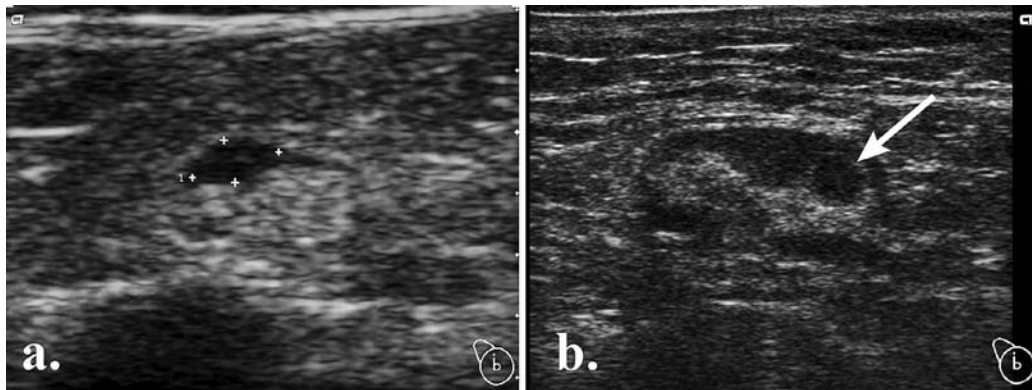

Fig 8. Focal cortical hypertrophy: a) benign nodule (calipers); b) malignant nodule (arrow).

Structural changes

Structural changes are, most often, encountered in malignant nodes and are absent in benign conditions.

Focal cortical nodules – also named focal cortical hypertrophy or eccentric cortical hypertrophy – indicate partial

tumor infiltration and represent a useful, although not very sensitive, sign for identifying metastatic nodes in the neck or in melanoma patients [1,2,8]. However, we have also observed such nodes in acute inflammatory lymphadenopathy; therefore the specificity of this sign is not absolute (fig 8).

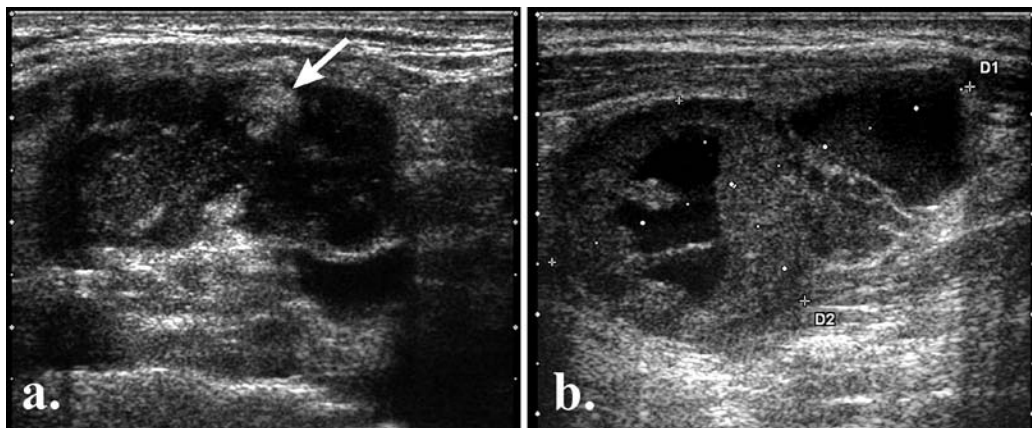

Fig 9. Intranodal necrosis: a) coagulation necrosis (arrow); b) liquefaction necrosis.



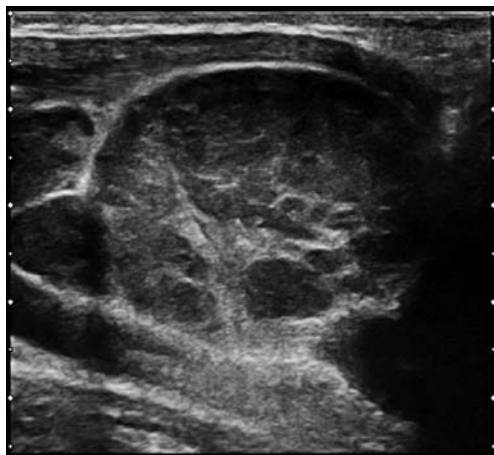

Fig 10. Intranodal reticulation in a lymphoma patient.

Intranodal necrosis indicates malignancy in most instances. It encompasses the coagulation or liquefaction type.

Coagulation necrosis appears as an echogenic focus that casts no shadow and shows no contact with the hilum or continuity with perinodal fat [1,8] (fig 9a). Although described in metastasis, it was observed in tuberculous nodes, as well. Therefore, this type of necrosis represents a sign of certainty for pathologic changes, without disease specificity.

Cystic or liquefaction necrosis appears as eccentric fluid areas within the structure of the lymph node (fig 9b). It is more frequent in squamous carcinoma metastases [8] but it may appear in any type of metastasis. In patients with papillary thyroid carcinoma, the presence of a cystic lymph node detected by ultrasonography is highly suggestive of locally metastatic disease [7,20]. When cytological findings are negative, confirmation of meta-

static papillary thyroid carcinoma may be achieved with thyroglobulin aspirate from cystic lymph nodes [20]. The pseudocystic appearance of lymphomatous nodes is a matter of low resolution transducers and belongs rather to the history of ultrasonography. True cystic necrosis in lymphomatous nodes is rare, encountered mostly in advanced stages or after radiation therapy [1].

However, tuberculous nodes as well as abscessed lymphadenopathy may present with nonmalignant cystic necrosis.

Reticulation describes the occurrence of thin echogenic lines that septate the hypoechoic solid texture of enlarged nodes, at times producing a micronodular appearance [1,8] (fig 10). This appearance indicates malignancy but is encountered mostly in lymphomas; therefore it has low sensitivity and unexplored specificity.

Calcification may indicate malignancy. Punctuate, peripheral microcalcifications, shadowing only at high resolution, are encountered in both papillary and medullary thyroid carcinomas [1,8] (fig 11a). They are due to psammoma bodies, reported to be formed by calcification of infarcted tips of malignant papillae or intravascular tumor thrombi [7,21]. Metastases from other types of tumors are not accompanied by calcification. In lymphoma, calcification is rarely encountered, most often after radiation therapy, is coarse and shadowing [1]. However, we encountered calcification in residual tuberculous adenopathy, as well (fig 11b).

Matting of the lymph nodes is suggestive of malignancy [8] (fig 12). This sign does not appear in reactive nodes [6]. The presence of matting suggests extracapsular spread of malignancy but it may also be observed after radiation therapy [1]. However, nonmalignant conditions such as tuberculosis also show matting [1,11]. In a study, matting was encountered in 83% of cases with

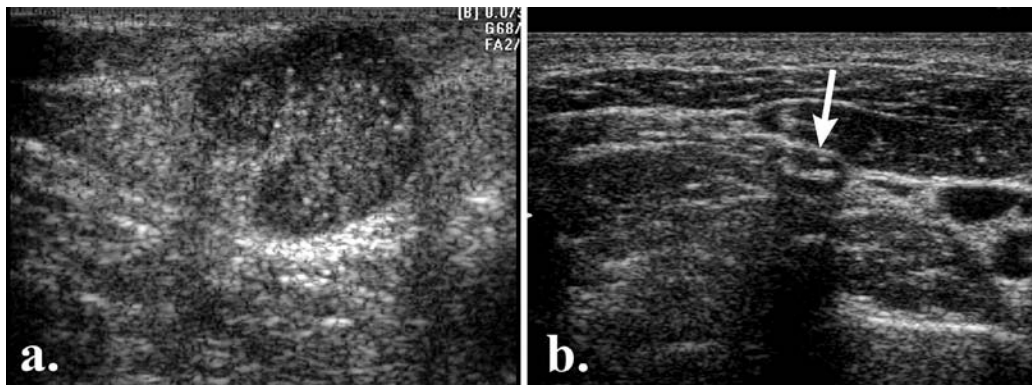

Fig 11. Intranodal calcification; a) sparse microcalcification in a thyroid cancer metastasis; b) coarse calcification in a tuberculous node (arrow).

tuberculous nodes, 66% cases with metastases and 14% of lymphoma cases [6].

Peripheral halo and perinodal edema are not encountered in reactive nodes, as well. These signs are suggestive of tuberculosis or malignancy [1,6,8,11].

Doppler criteria

Absence or presence of flow is a low specificity feature. Absence of flow within the lymph node is encountered in small benign nodes. It has been observed that normal or reactive nodes may have an avascular appearance and that, in normal volunteers, roughly 90% of normal lymph nodes with a maximum transverse diameter more than 5 mm show vessels in the hilum [10]. Malignant nodes are vascularized. However, necrotic areas lack Doppler signals. Depiction of nodal vascularization is highly dependent on machine settings and sensitivity.

Vessel location and distribution, as assessed with color or power Doppler, has a much higher importance. The vast majority of benign nodes present central hilar vessels [12]. The hilar signal appears as Y-shaped or club-shaped color signals that occupy the central, hilar region of the lymph node [22] (fig 13 a). Hilar vascular signals may be identified with power Doppler even if the hilum is not apparent on the gray scale image [9].

Malignant nodes show vessels in the parenchyma, at the periphery (capsular flow) or display a mixed hilar and peripheral pattern [8]. The parenchymal flow is seen as multiple signals, variably colored and scattered in the nodal cortex and medulla [22] (fig 13 b). When nodal metastasis was diagnosed on the basis of the presence of parenchymal color signal, sensitivity was 83% and specificity 98% [22]. As most of malignant nodes show peripheral or mixed flow, it was stated that the

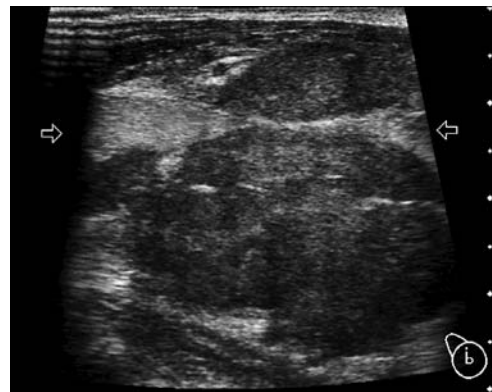

Fig 12. Lymph node matting. Multiple malignant nodes are fused in a single, ill defined mass.

distribution of intranodal vascularity is more useful than impedance indices in differentiating malignant from benign lymphadenopathy in the neck. It is easier to evaluate the distribution of the vessels and the results are readily applicable in routine clinical practice [12].

Some critical studies have shown that color - flow criteria may alter psychological confidence but may not alter the conclusion reached by gray-scale criteria. The suggestion was that “power Doppler sonographic features could assist observers who are less experienced in sonographic diagnosis of the lymph node by providing information in interpreting gray-scale sonographic findings that are critical for predicting metastatic or benign lymph nodes, such as the presence or absence of hilar echoes” [23].

A study by Ahuja et al [13] showed that power Doppler sonography contributed to the diagnosis in 5% of patients with metastatic nodes and 17% of nonmetastatic nodes, indicating that power Doppler is not necessary for

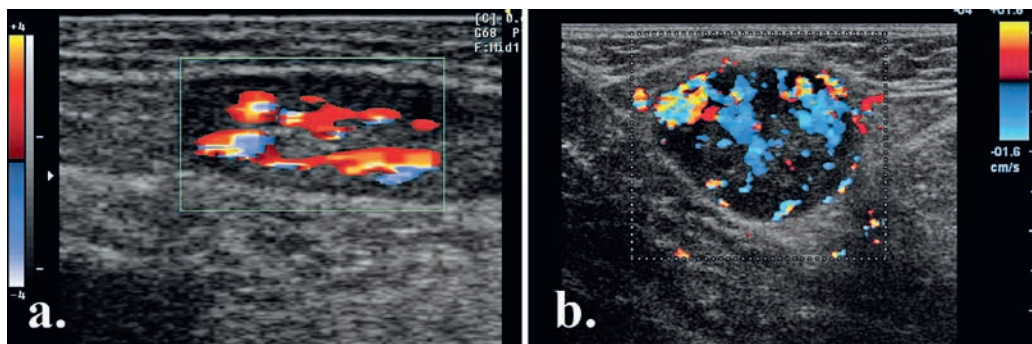

Fig 13. Nodal vascular pattern: a) benign, central, hilar vessels; b) malignant, mixed peripheral and central increased vascularization.

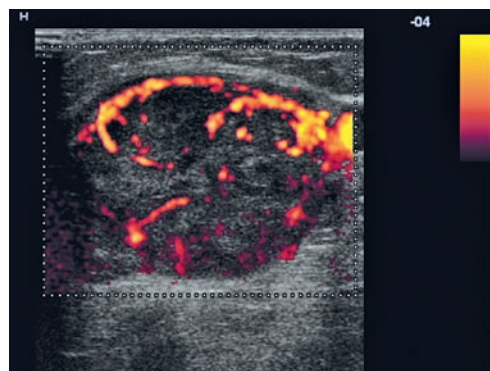

Fig 14. Malignant node with multiple feeders and chaotic intranodal vascular branching.

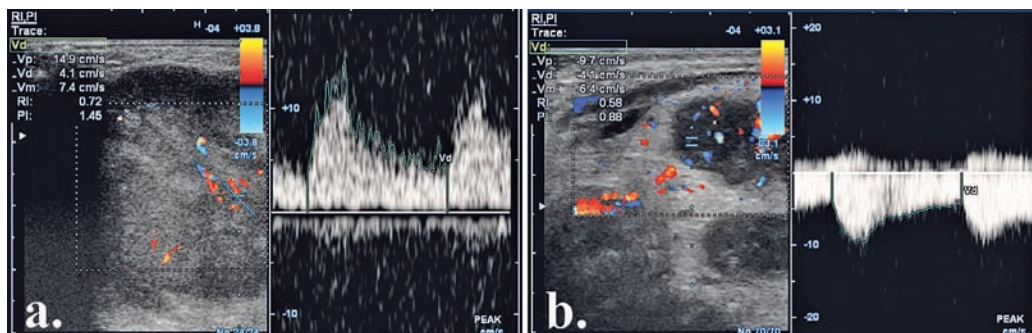

Fig 15. Flow impedance in malignant nodes: a) relatively high impedance; b) very low impedance.

every case, in routine clinical practice. It may be useful especially in patients where grey-scale sonographic features are equivocal.

The **number and location of vascular pedicles** as well as the **distribution of vessels** are other noteworthy observations. Benign nodes display a single vascular pedicle, entering the hilum while malignant nodes show multiple pedicles, invading the cortex. Whereas benign nodes show a regular radial distribution of the vessels, starting in the hilum, in malignant nodes the vessel dis-

tribution is chaotic [4,5] (fig 14). In tuberculosis, hilar vessels may be dislodged by necrosis, creating a chaotic pattern, as well [8].

Flow impedance, as expressed by the values of RI and PI, has also been studied as a diagnostic criterion. Theoretically, low impedance, produced by vasodilatation, is encountered in inflammation while vessel compression by tumor cells leads to increased impedance.

In normal or reactive lymph nodes, as the size of the nodes increases, the intranodal blood flow velocity in-

creases significantly, as well, whereas there is no significant variation in the vascular resistance [10] (fig 15).

Clinically, although metastatic nodes tended to have higher intranodal vascular resistance than reactive nodes, there was considerable overlap of the parameters between the two groups [12]. The cut-off value of 0, 7 for RI yielded a sensitivity of 86% and a specificity of 70%. For PI, the cut-off value of 1, 4 had a sensitivity of 80% and a specificity of 86% [1]. Therefore, the role of intranodal vascular resistance in routine clinical practice is considered to be of limited value.

Peculiar types of lymphadenopathy

Typical **normal or reactive nodes** are small, oval (L/S > 2) or elongated, with sharp margins, present an echogenic central hilum and a hypoechoic, uniformly thick peripheral parenchyma, with no or central hilar vascularization of low impedance. The size and appearance do not change over time or there is progressive shrinking [14]. However, irregular margins, hypoechoic center or absence of hilum in were found in 7 – 9% of reactive lymph nodes [6].

Tuberculous nodes are rounded (L/S = 1.8), hypoechoic with no visible hilum, with blurred margins or matting and perinodal edema [6]. Cystic necrosis and internal echoes are often encountered. The Doppler appearance may mimic malignancy due to vessel displacement by necrosis [6,8]. We noted that the lymph node capsule, when intact, appears thickened and that microcalcifications may be observed in tuberculous nodes, as well [24].

Other nonmalignant inflammatory disease of the nodes may present confusing US appearance.

Histiocytic necrotizing lymphadenitis (Kikuchi - Fujimoto disease) is localized in the neck. The nodes are benign in aspect: hypoechoic, oval, with present hilum and hilar vessels [8].

Eosinophilic hyperplastic lymphogranuloma (Kimura disease) is an autoimmune condition in which the appearance of the nodes is typically benign except for the rounded shape [8].

In **sinus histiocytosis** (Rosai-Dorfman disease), the massive neck lymphadenopathy has an appearance indicative of malignancy (hypoechoic, rounded, no hilum, peripheral or mixed vascularization). The differential diagnosis requires pathology [8].

Lymphoma, both Hodgkin and non-Hodgkin, present an evocative appearance. Multiple, large, rounded nodes with L/S around 1.5 [6] with sharp margins and nodal reticulation present mixed, peripheral and hilar vessels with impedance greater than in TB but less than in metastasis, although no clear limits exist [1,8]. Change of size over time is indicative of response to treatment.

Color or power Doppler is also useful in monitoring response to treatment, as quick reduction of vessel signal indicates not only favorable response but also prolonged remission. On the other hand, impedance indices do not correlate with response to therapy and are, therefore, of limited prognostic value [1].

Nodal metastases show peculiarities according to their source and location.

Cervical metastases have various sources. Thyroid carcinoma, pharynx, larynx and upper esophageal tumors metastasize in the internal jugular group. Nasopharyngeal carcinoma spreads to the upper neck and posterior triangle nodes. Oral cavity tumors metastasize to the submandibular and upper cervical regions. Tumors of infraclavicular organs such as breast and lung may produce metastases to the supraclavicular fossa and the posterior triangle [1]. Most epithelial metastatic nodes are rounded (L/S around 1.2) [6] and display the typical malignant features presented above. Gray scale US is credited with a sensitivity of 95% and a specificity of 83% in differentiating metastatic from reactive neck nodes [8]. When the diagnostic criteria are both peripheral parenchymal flow on power Doppler and a transverse to longitudinal ratio greater than 0.65, the diagnostic accuracy reaches 92% sensitivity and 100% specificity [22]. Sonography performed better than CT for detecting metastatic nodes in patients with head and neck squamous cell carcinoma [17].

Lung cancer metastases to the supraclavicular nodes (up to 4 cm above the clavicle) were detected by sonography with a sensitivity of 100%, better than CT (83%), not to mention palpation (33%), if the indication for biopsy was set at greater than 5 mm nodal transverse diameter [25]. Detection of supraclavicular malignant nodes leads to upstaging of lung cancer and may prevent adrenal biopsy.

Thyroid cancer metastases are located, in most cases, in the lower neck [18]. Echogenic cortex, microcalcifications and cystic changes are more often encountered in this type of nodal metastasis, but all the common features of malignant nodes are usually present. Increase of short axis diameter is the best predictor of metastatic nodes and the presence of normal hilar blood flow, hilar echoes, or both is the best predictor for reactive nodes [17].

It has been stated that “clinicians should strongly consider surgical resection of cystic lymph nodes regardless of the preoperative cytological findings by FNAB” [20]. In fact, FNAB is far from being a golden standard since it may induce false results, as shown by a study of Sohn et al. In this study, FNAB was performed, in thyroid cancer patients, in all nodes with suspicious US features. After node resection, pathology was compared with FNAB. It was shown that malignancy was present in 87.5% of the nodes with smears read as macrophages without malignancy.

nant cells, in 71.4% of the smears with cell paucity and in 34.4% of the cases read as negative for malignancy. The authors concluded that lymph nodes with suspicious US features should not be neglected, even if they do not contain malignant cells on FNAB cytology [7].

US is more sensitive than CT for the detection of lateral neck metastases (level II – V). CT is better than US only for central nodes (level VI) [21].

Breast cancer metastases in the axillary nodes appear as homogenous hypoechoic nodes, without hilum, and diffuse or focal cortical thickening [19]. The incidence of positive US nodes increases with the size of the primary tumor. US identifies 88% of the sentinel positive nodes and has a false negative rate of around 11% [26]. Preoperative axillary US was able to exclude 96% of the N2 and N3 invasive ductal carcinoma metastases but the performance was significantly worse in invasive lobular cancer [19]. A metaanalysis of recent published papers [27] concluded that US has a moderate sensitivity but good specificity in diagnosing axillary breast cancer metastases. Therefore negative sonographic results do not exclude this type of metastasis. Another study found the positive predictive value of the postchemotherapy ultrasound for predicting pathologic nodal involvement to be 83%, but the negative predictive value was only 52% and palpation showed similar values [28]. These authors concluded that a negative post-neoadjuvant chemotherapy axillary US or physical examination does not predict pathologic node status.

Melanoma metastases in the superficial lymph nodes appear as oval or rounded nodes without echogenic hilum (stringent criteria) and focal cortical hyperplasia or irregular margins (suspicious nodes) [2]. US has the sensitivity of 77% and specificity 98% when using the stringent criteria. Adding the elements of suspicious nodes lowers the specificity without adding to the sensitivity. US proved to be clearly superior to palpation in the early detection of regional lymph node metastasis from melanoma [2]. We noted that melanoma nodes are hypervascular even at small size. This complies with the description of Voit et al [29] where early peripheral perfusion is followed by focal cortical thickening, parenchymal widening and progressive indentation of the hilum. Other recent papers have shown the value of US not only for lymph node metastasis detection but also for the detection of satellite metastasis, in-transit metastasis, selection for sentinel lymph node biopsy procedure, patient follow-up, detection of recurrence and US-guided intervention [30-32].

Recent developments

Contrast enhanced ultrasound with intravenous injection may depict the increased vascularization in meta-

static lymph nodes, which seems to be associated with an increased number of large blood vessels. In spite of the fact that color Doppler was useful in depicting aspects that allow distinguishing between benign and malignant nodes in the neck, a definitive differentiation remains difficult [33]. Dynamic contrast assessment of lymphoma nodes showed a time to peak delay after treatment [1]. In melanoma patients, intravenous contrast enhanced US differentiated hypoechoic metastatic focal cortical thickening from normoechoic nonmetastatic thickening with a sensitivity of 100% and specificity of 92% [34].

Contrast was injected intradermally in an animal model of melanoma. The real-time visualization of lymph drainage allowed easier detection of sentinel lymph nodes and detection of unexpected locations, which might have, otherwise, been missed [35,36].

Recently, periareolar contrast injection in humans allowed for detection of breast lymphatics and identification of sentinel lymph nodes in the axilla [37]. However, larger studies of statistical significance in humans are necessary to determine whether US improves the outcome or reduces the cost of treatment [38].

Real time elastography uses relative node stiffness to depict rigid areas attributable to malignancy. Some of the results of our group are presented in this issue of the journal [39]. However, as elastography is still an emerging diagnostic application for lymph node malignancy, a separate review will be dedicated to this technique.

Conclusions

No single US sign is absolutely accurate in diagnosing peripheral lymph node malignancy. The association of signs, however, produces a highly suggestive appearance in most cases, and makes of ultrasonography an extremely useful diagnostic means. Critical appraisal of gray-scale signs is crucial for an accurate diagnostic approach. Doppler contributes to the diagnostic confidence. New techniques are on the way to further enhance the applications of US in peripheral lymph node disease.

Conflict of interest: none

References

1. Ahuja AT, Ying M, Ho SY, et al. Ultrasound of malignant cervical lymph nodes. *Cancer Imaging* 2008;8:48-56.
2. Saia P, Bernard M, Beauchet A, Bafounta ML, Bourgault-Villada I, Chagnon S. Ultrasonography using simple diagnostic criteria vs palpation for the detection of regional

- lymph node metastases of melanoma. *Arch Dermatol* 2005;141:183-189.
3. Gritzmann N, Czembirek H, Hajek P, Karmel F, Frühwald F. Sonographic anatomy of the neck and its importance in lymph node staging of head and neck cancer. *Rofo* 1987;146:1-7.
 4. Gritzmann N. Sonography of the neck: current potentials and limitations. *Ultraschall Med* 2005;26:185-196.
 5. Gritzmann N, Hollerweger A, Macheiner P, Rettenbacher T. Sonography of soft tissue masses of the neck. *J Clin Ultrasound* 2002;30:356-373.
 6. Khanna R, Sharma AD, Khanna S, Kumar M, Shukla RC. Usefulness of ultrasonography for the evaluation of cervical lymphadenopathy. *World J Surg Oncol* 2011;9:29.
 7. Sohn YM, Kwak JY, Kim EK, Moon HJ, Kim SJ, Kim MJ. Diagnostic approach for evaluation of lymph node metastasis from thyroid cancer using ultrasound and fine-needle aspiration biopsy. *AJR Am J Roentgenol* 2010;194:38-43.
 8. Ahuja AT, Ying M. Sonographic evaluation of cervical lymph nodes. *AJR Am J Roentgenol* 2005;184:1691-1699.
 9. Ahuja A, Ying M, King A, Yuen HY. Lymph node hilus: gray scale and power Doppler sonography of cervical nodes. *J Ultrasound Med* 2001;20:987-992.
 10. Ying M, Ahuja A, Brook F, Metreweli C. Vascularity and grey-scale sonographic features of normal cervical lymph nodes: variations with nodal size. *Clin Radiol* 2001;56:416-419.
 11. Ahuja A, Ying M. Sonography of neck lymph nodes. Part II: abnormal lymph nodes. *Clin Radiol* 2003;58:359-366.
 12. Ahuja AT, Ying M, Ho SS, Metreweli C. Distribution of intranodal vessels in differentiating benign from metastatic neck nodes. *Clin Radiol* 2001;56:197-201.
 13. Ahuja A, Ying M. Sonographic evaluation of cervical lymphadenopathy: is power Doppler sonography routinely indicated? *Ultrasound Med Biol* 2003;29:353-359.
 14. van den Brekel MW, Castelijns JA, Snow GB. The size of lymph nodes in the neck on sonograms as a radiologic criterion for metastasis: how reliable is it? *AJNR Am J Neuroradiol* 1998;19:695-700.
 15. Yonetsu K, Sumi M, Izumi M, Ohki M, Eida S, Nakamura T. Contribution of doppler sonography blood flow information to the diagnosis of metastatic cervical nodes in patients with head and neck cancer: assessment in relation to anatomic levels of the neck. *AJNR Am J Neuroradiol* 2001;22:163-169.
 16. Kim HC, Han MH, Do KH, et al. Volume of cervical lymph nodes using 3 D ultrasonography. Differentiation of metastatic from reactive lymphadenopathy in primary head and neck malignancy. *Acta Radiol* 2002;43:571-574.
 17. Sumi M, Ohki M, Nakamura T. Comparison of sonography and CT for differentiating benign from malignant cervical lymph nodes in patients with squamous cell carcinoma of the head and neck. *AJR Am J Roentgenol* 2001;176:1019-1024.
 18. Kuna SK, Bracic I, Tesic V, Kuna K, Herceg GH, Dodig D. Ultrasonographic differentiation of benign from malignant neck lymphadenopathy in thyroid cancer. *J Ultrasound Med* 2006;25:1531-1537.
 19. Neal CH, Daly CP, Nees AV, Helvie MA.- Can preoperative axillary US help exclude N2 and N3 metastatic breast cancer? *Radiology* 2010;257:335-341.
 20. Landry CS, Grubbs EG, Busaidy NL, et al. Cystic lymph nodes in the lateral neck as indicators of metastatic papillary thyroid cancer. *Endocr Pract* 2011;17:240-244.
 21. Choi JS, Kim J, Kwak JY, Kim MJ, Chang HS, Kim EK. Preoperative staging of papillary thyroid carcinoma: comparison of ultrasound imaging and CT. *AJR Am J Roentgenol* 2009; 193:871-878.
 22. Arijii Y, Kimura Y, Hayashi N, et al. Power Doppler sonography of cervical lymphnodes in patients with head and neck cancer. *AJNR Am J Neuroradiol* 1998;19:303-307.
 23. Chikui T, Yonetsu K, Nakamura T. Multivariate feature analysis of sonographic findings of metastatic cervical lymph nodes: contribution of blood flow features revealed by power Doppler sonography for predicting metastasis. *AJNR Am J Neuroradiol* 2000;21:561-567.
 24. Butnaru A, Dudea SM, Șerban A, Itu C, Ciule L. Ultrasound – histopathological correlations in tuberculous adenitis. *Rev Rom Ultrason* 2003;5:191-197.
 25. van Overhagen H, Brakel K, Heijnenbroek MW, et al. Metastases in supraclavicular lymph nodes in lung cancer: assessment with palpation, US and CT. *Radiology* 2004;232:75-80.
 26. Sato K, Tamaki K, Tsuda H, et al. Utility of axillary ultrasound examination to select breast cancer patients suited for optimal sentinel node biopsy. *Am J Surg* 2004;187:679-683.
 27. Alvarez S, Anorbe E, Alcorta P, Lopez F, Alonso I, Cortes J. Role of sonography in the diagnosis of axillary lymph node metastases in breast cancer: a systematic review. *AJR Am J Roentgenol* 2006;186:1342-1348.
 28. Klauber-Demore N, Kuzmiak C, Rager EL, et al. High-resolution axillary ultrasound is a poor prognostic test for determining pathologic lymph node status in patients undergoing neoadjuvant chemotherapy for locally advanced breast cancer. *Am J Surg* 2004;188:386-389.
 29. Voit C, Van Akkooi AC, Schafer-Hesterberg G, et al. Ultrasound morphology criteria predict metastatic disease of the sentinel nodes in patients with melanoma. *J Clin Oncol* 2010;28:847-852.
 30. Catalano O. Critical analysis of the ultrasonographic criteria for diagnosing lymph node metastasis in patients with cutaneous melanoma: a systematic review. *J Ultrasound Med* 2011;30:547-560.
 31. Catalano O, Siani A. Cutaneous melanoma: role of ultrasound in the assessment of locoregional spread. *Curr Probl Diagn Radiol* 2010;39:30-36.
 32. Catalano O, Caraco C, Mozzillo N, Siani A. Locoregional spread of cutaneous melanoma: sonography findings. *AJR Am J Roentgenol* 2010;194:735-745.
 33. Zenk J, Bozzato A, Steinhart H, Greess H, Iro H. Metastatic and inflammatory cervical lymph nodes as analyzed by contrast-enhanced color-coded Doppler ultrasonography: quantitative dynamic perfusion patterns and histopathologic correlation. *Ann Otol Rhinol Laryngol* 2005;114:43-47.

34. Rubaltelli L, Beltrame V, Tregnaghi A, Scagliori E, Frigo AC, Stramare R. Contrast-enhanced ultrasound for characterizing lymph nodes with focal cortical thickening in patients with cutaneous melanoma. *AJR Am J Roentgenol* 2011;196:W8-W12.
35. Goldberg BB, Merton DA, Liu JB, et al. Sentinel lymph nodes in a swine model with melanoma: contrast-enhanced lymphatic US. *Radiology* 2004; 230:727-734.
36. Goldberg BB, Merton DA, Liu JB, et al. Contrast-enhanced ultrasound imaging of sentinel lymph nodes after peritumoral administration of Sonazoid in a melanoma tumor animal model. *J Ultrasound Med* 2011;30:441-453.
37. Sever AR, Mills P, Jones SE, et al. Preoperative sentinel node identification with ultrasound using microbubbles in patients with breast cancer. *AJR Am J Roentgenol* 2011; 196:251-256.
38. Bude RO. Does contrast-enhanced US have potential for sentinel lymph node detection? *Radiology* 2004;230:603-604.
39. Lenghel M, Bolboacă S, Botar-Jid C, Baciut Gr, Dudea SM. The value of a new score for sonoelastographic differentiation between benign and malignant cervical lymph nodes. *Med Ultrason* 2012;4:267-273.